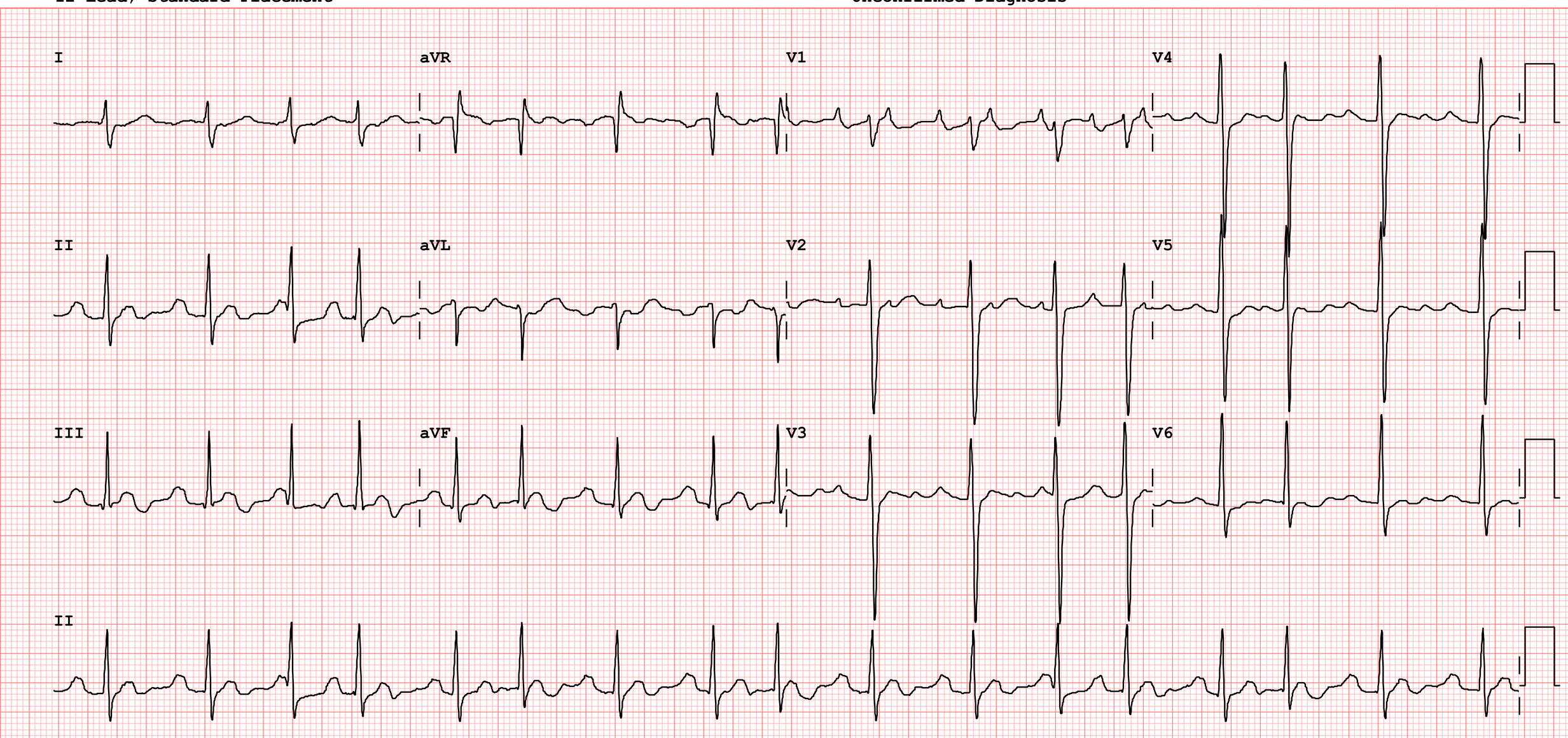
BANDYALA PADMA 17/09/2020 10:35:58

45 Years Female SRINIVASA HEART CENTRE,HNK,WGL.

Rate	99	. SECOND DEGREE AV BLOCK, MOBITZ II	multiple P waves
RR	606	. ATRIAL PREMATURE COMPLEXES	SV complexes w/ short R-R intvls
PR	53	. BIATRIAL ENLARGEMENT	P>80mS,<-0.15mV V1 &>0.30mV 2 lds
QRSD	94	. RIGHT AXIS DEVIATION	QRS axis (100,269)
QT	358	. CONSIDER LEFT VENTRICULAR HYPERTROPHY	(S V1/V2+R V5/V6) >3.25mV
QTcB	460	. NONSPECIFIC T ABNORMALITIES, INFERIOR LEADS	T <-0.10mV, II III aVF
QTcF	423	. ST ELEVATION, CONSIDER INFERIOR INJURY	ST >0.08mV, II III aVF
--AXIS--			
P	0		
QRS	108		
T	-4		

- ABNORMAL ECG -

12 Lead; Standard Placement Unconfirmed Diagnosis



Device: Speed: 25 mm/sec Limb: 10 mm/mV Chest: 10.0 mm/mV F 60~ 0.15-150 Hz 100B CL P?